



Endoscopic Duodenal Mucosal Resurfacing (DMR) Improves Glycemic and Hepatic Parameters in Patients with Type 2 Diabetes: Data from a First-in-Human Study

Manoel Galvao Neto, MD¹, <u>Harith Rajagopalan, MD, PhD²</u>, Pablo Becerra, MD³, Patricia Rodriguez³, Paulina Vignolo, MD³, Jay Caplan, MBA², Leonardo Rodriguez, MD³

¹Gastro Obeso Center, Sao Paulo, Brazil & Florida International University, Miami, FL, USA ²Fractyl Laboratories, Inc., Waltham, MA, USA ³CCO Clinical Center for Diabetes, Obesity & Reflux, Santiago, Chile

Disclosures

Harith Rajagopalan, MD, PhD

- Employee and shareholder: Fractyl Laboratories, Inc.
- Fractyl Laboratories provided funding for this study



Background

Bariatric surgeries that prevent nutrient contact with the duodenum improve measures of metabolism in type 2 diabetes (T2D), including indicators of fatty liver disease

▶ Revita™ duodenal mucosal resurfacing (DMR) may offer similar metabolic benefit

Aim

- To assess procedural safety in patients with suboptimally controlled T2D
 - HbA1c > 7.5% on \geq 1 anti-diabetic agent
- To evaluate the effect of Revita DMR on metabolic parameters

The Central Role of Insulin Resistance

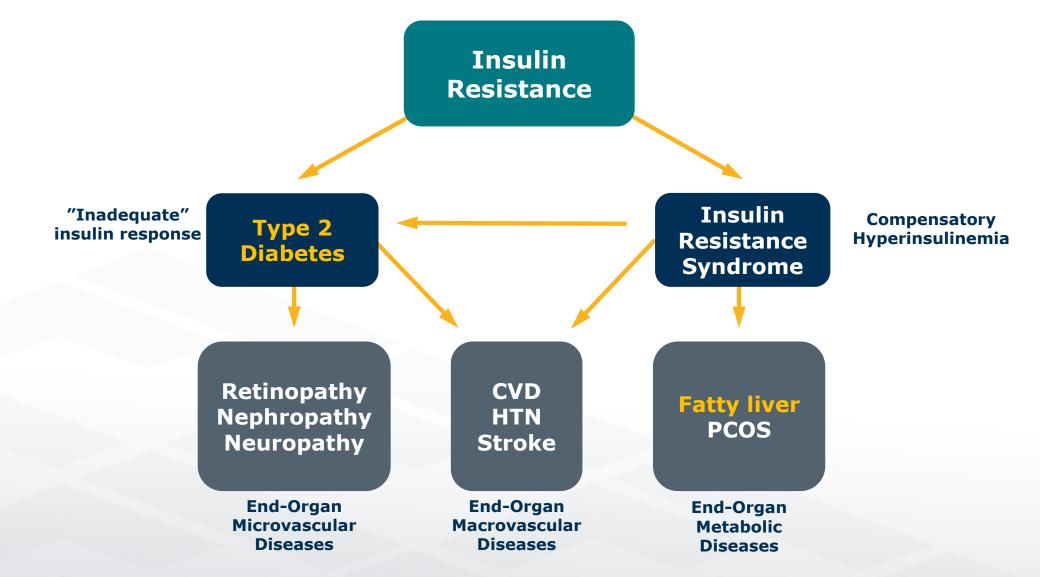

Revita DMR: Pathophysiologic Principle

- Bypass of upper GI tract (surgery, sleeve) exerts potent effects on metabolism through insulin sensitizing pathways
- Nutrient re-exposure to the 'Roux' elicits return to hyperglycemia
- Abnormal hypertrophy of mucosa noted in diabetics' upper GI tract
- Abnormal entero-endocrine cell subpopulation in upper GI mucosa of diabetic patients

Pories et al. Ann Surg. 222 (3): 339–50, 1995; Rohde et al. BMJ. 3(9), 2013; Dirksen et al. Diabetes Care. 33(2):0–2, 2010; Verdam et al. JCEM. 96(2):E379–83, 2011; Theodorakis et al. AJP. 290(3):E550–9, 2006; Gniuli et al. Diabetologia. 53(10):2233–40, 2010

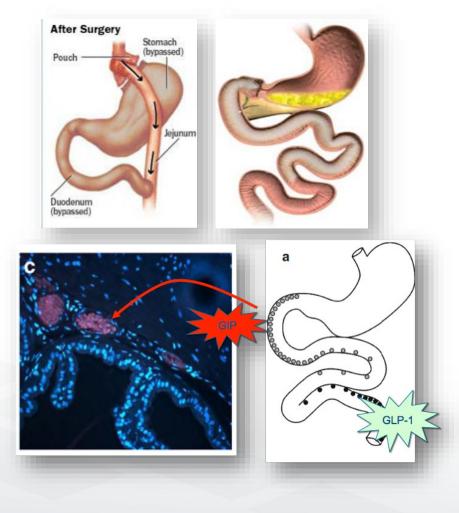

Revita DMR Procedure

- Minimally invasive upper endoscopic therapy using an innovative balloon catheter
- Targets duodenal mucosa between Ampulla of Vater and Ligament of Treitz
- Procedural Steps
 - Size duodenum and lift sub-mucosal space with saline injection to create protective barrier
 - Circumferentially ablate superficial mucosa using a hydrothermal approach to stimulate regeneration
 - Procedure duration ~60 minutes
- No implant, sutures or surgery

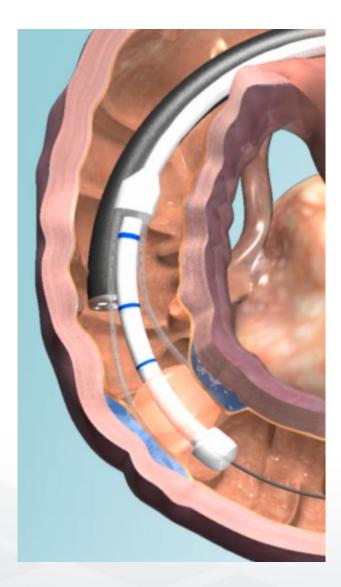

First-in-Human Study: Methods

- Single center, single arm study performed in Santiago, Chile, in patients with suboptimally controlled T2D
- Thermal ablation performed on either a short (n=11; mean 3.4 cm) or long (n=28; mean: 9.3 cm) segment of duodenum
- Procedures performed by trained endoscopists with patients under anesthesia
- > 2-week, low calorie, graduated diet for all patients postprocedure (liquids→soft→puree)
- No specific recommendation on post-procedure management of anti-diabetic medication
- Post-procedure endoscopies performed at 1 and 3 months

Study Details

Inclusion criteria

- Age 28-75
- BMI 24-40
- HbA1c 7.5-12%
- Disease diagnosed <10 years
- Fasting c-peptide >1 ng/ml
- ≥ 1 oral anti-diabetes medicine (Rx)

> Exclusion criteria

- Prior GI surgery that would preclude procedure
- Anatomical abnormalities
- Anti-GAD Ab+
- Injectable anti-diabetes Rx

Patient characteristics	Value (N=44)		
Age, yrs (range)	53.4 +/- 7.5 (38-65)		
Sex, n (%)			
Female	16 (36)		
Male	28 (64)		
Weight, kg	84.4 +/- 11.9		
Height, cm	165.3 +/- 8.4		
BMI, kg/m ²	30.8 +/- 3.5		
Systolic BP, mmHg	122.0 +/- 14.2		
Diastolic BP, mmHg	77.0 +/- 8.1		
Duration T2D, yrs (range)	5.7 +/- 2.2 (0.2-9.7)		
HbA1c, %	9.6 +/-1.4		
FPG, mg/dL %	187 +/-58		
Oral anti-diabetic Rx			
Metformin, n (%)	42 (98)		
Sulfonylurea, n(%)	16 (37)		

Data are mean ± SD or n (%), unless otherwise indicated.

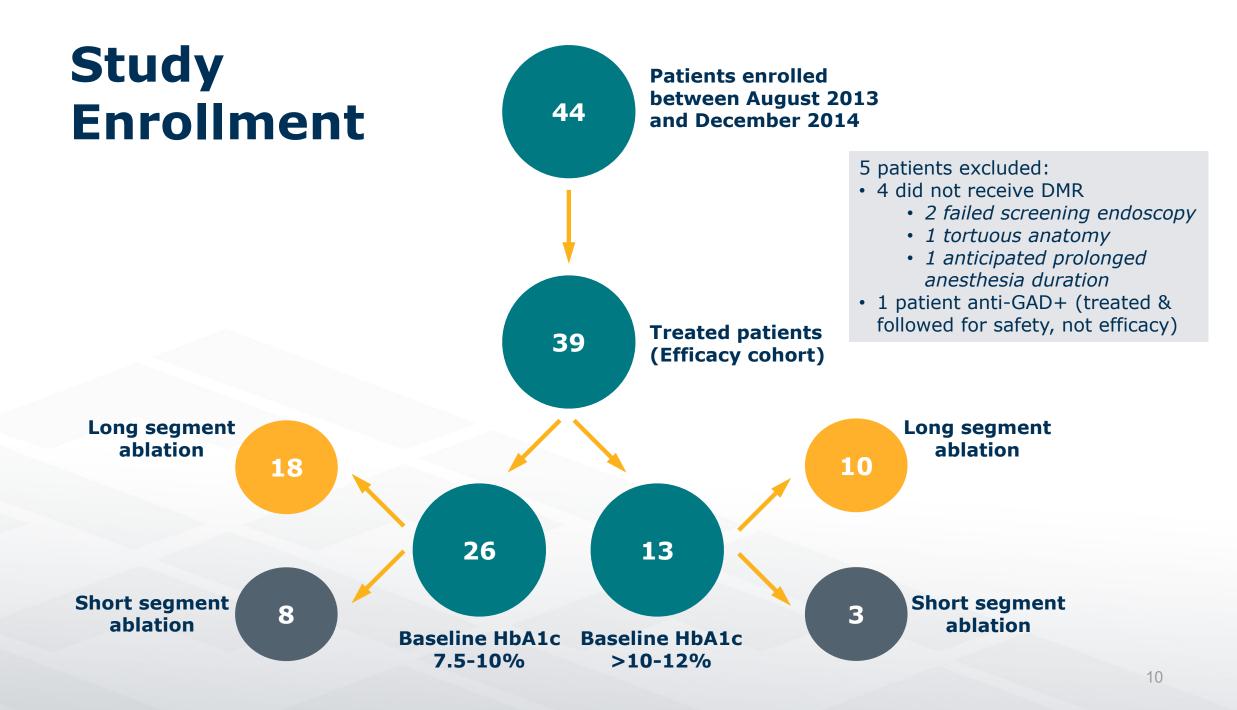

Safety & Tolerability

- Procedure well tolerated with minimal GI symptoms
- > No difficulty tolerating oral diet in the days after the procedure
- AEs generally mild in severity & tended to occur in immediate postprocedure period
- Most common AE was transient abdominal pain due to air insufflation/endotracheal intubation (8/40 patients)
- Most significant AE was duodenal stenosis (3/40 patients)
 - All cases occurred within the first 6 weeks post-procedure
 - Non-emergent and resolved with endoscopic balloon dilation
 - No new cases after procedure and device improvements
- No GI bleeds, perforation, pancreatitis, malabsorption
- No severe hypoglycemia

Safety & Tolerability: Endoscopy Findings

Follow up endoscopies at 1 & 3 months showed intact mucosa with unremarkable mucosal plicae, indicating full mucosal healing

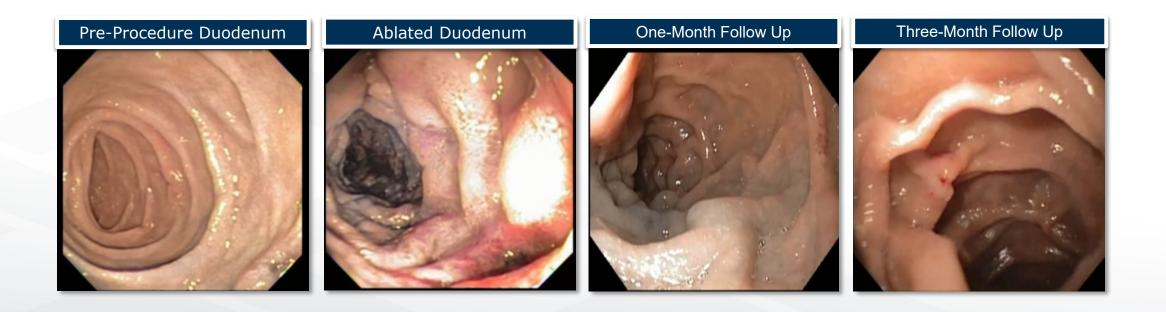

Efficacy

- DMR procedure elicited improvements in glycemia (meal challenge plasma glucose, HbA1c)
 - HbA1c reduction of 1.2% at 6 months in efficacy cohort (n=39)
- More robust glycemic effect observed among long segment cohort (n=28)
 - 2.5% reduction in baseline mean HbA1c at 3 months postprocedure vs 1.2% with short segment DMR (p<0.05)
- Modest weight reduction, but no correlation between weight loss and glycemic improvement
- Robust reduction in hepatic transaminase levels (AST, ALT)

Overview: Changes in Metabolic Parameters in LS Cohort

	Screening	1 Month	3 Month	6 Month	Normal*
HbA1c - %	9.6±1.4	7.9±1.1	7.1 ± 0.9	8.2±1.6	4.0-6.0
Weight - kg	86±11	82±11	83±12	85±11	
ALT - IU/L	40±23	32±17	27±14	27±12	≤ 38
AST - IU/L	32±17	27±11	23±8	22±6	≤ 40

*Normal range based on ranges reported by lab that processed the samples. All numbers reported as mean \pm SD.

DMR Improves Glycemic Measures: Long Segment Cohort (n=28)

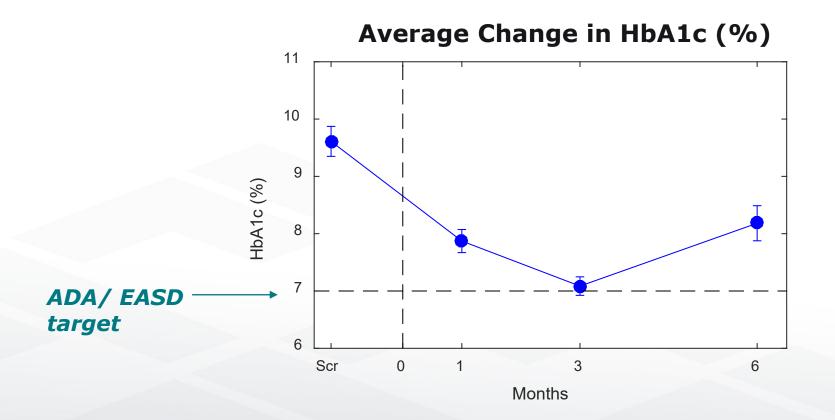

- HbA1c reduction of 1.4% at 6 months (p<0.001 for change from screening)
- 14/28 patients had reduction in concomitant anti-diabetic medications post-procedure

Hepatic Transaminase Changes by Tertile

Lowering of ALT and AST more pronounced in subjects with elevated pre-treatment levels

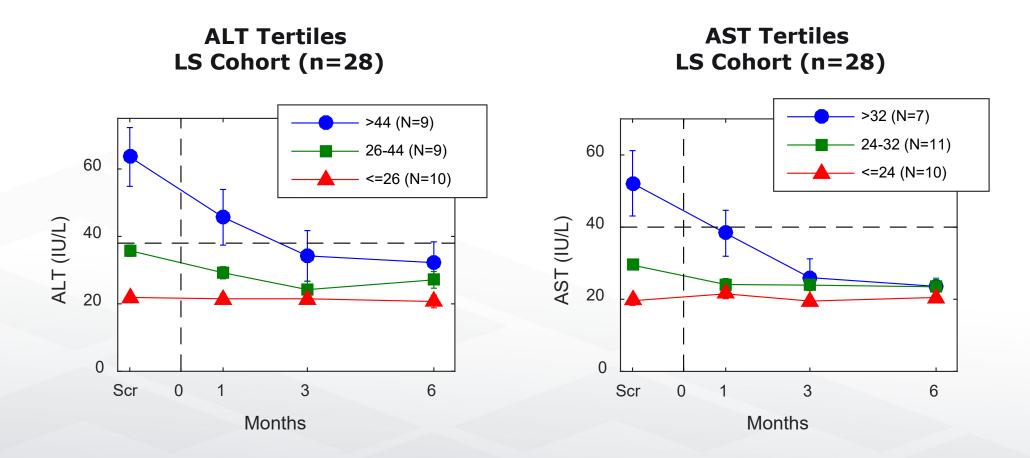

DMR Reduced ALT and AST in Patients with Radiological Evidence of NAFLD

> Metabolic benefits seen in 22 patients with incidental finding of fatty liver on ultrasound

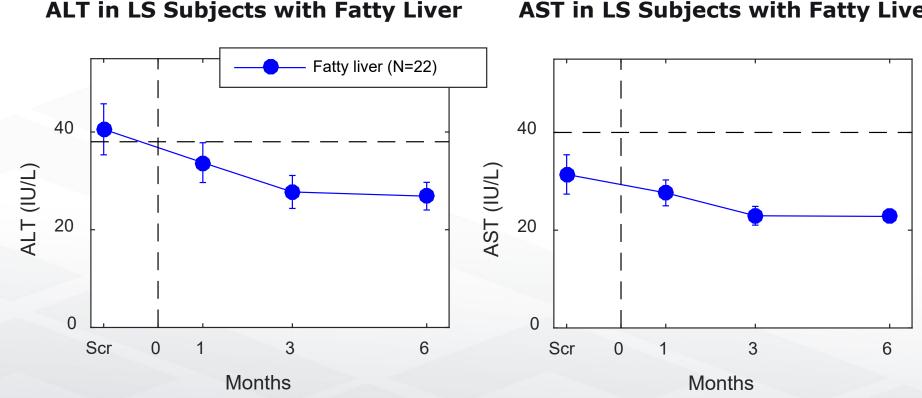

AST in LS Subjects with Fatty Liver

Conclusions

DMR improves metabolic control in T2D patients, including a robust and sustained lowering of hepatic transaminase levels

DMR offers the potential for a single-point intervention that improves both glycemia and fatty liver

Further study in patients with fatty liver disease is warranted